FACET DENERVATION



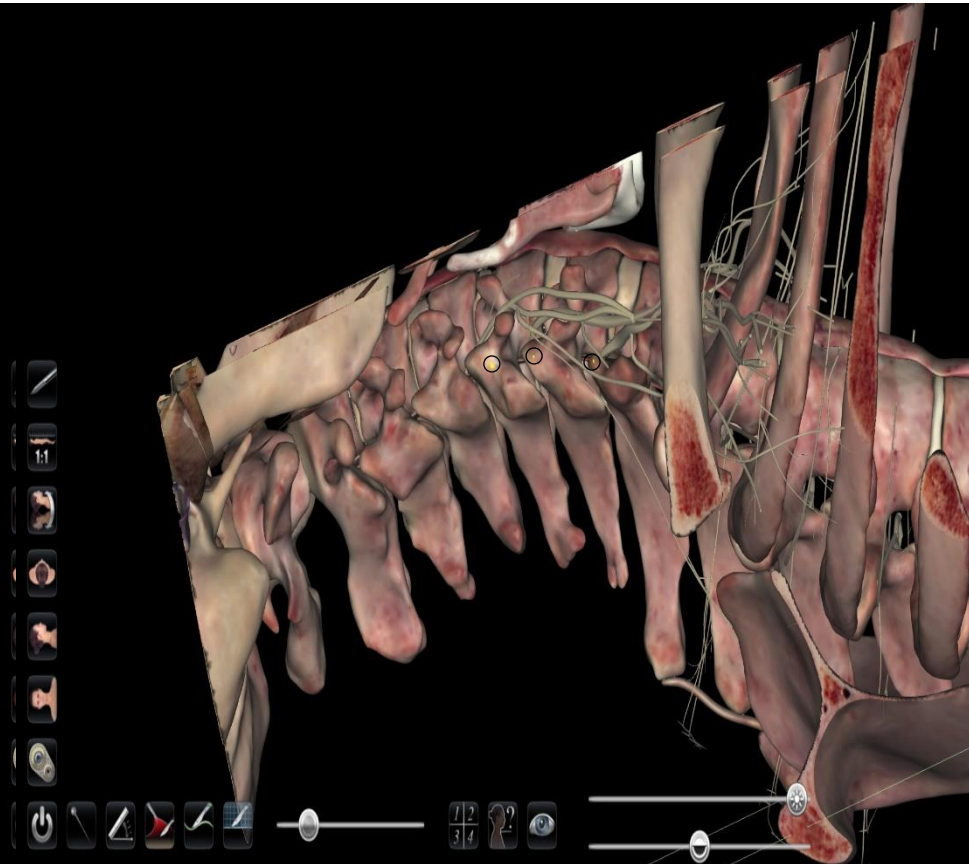

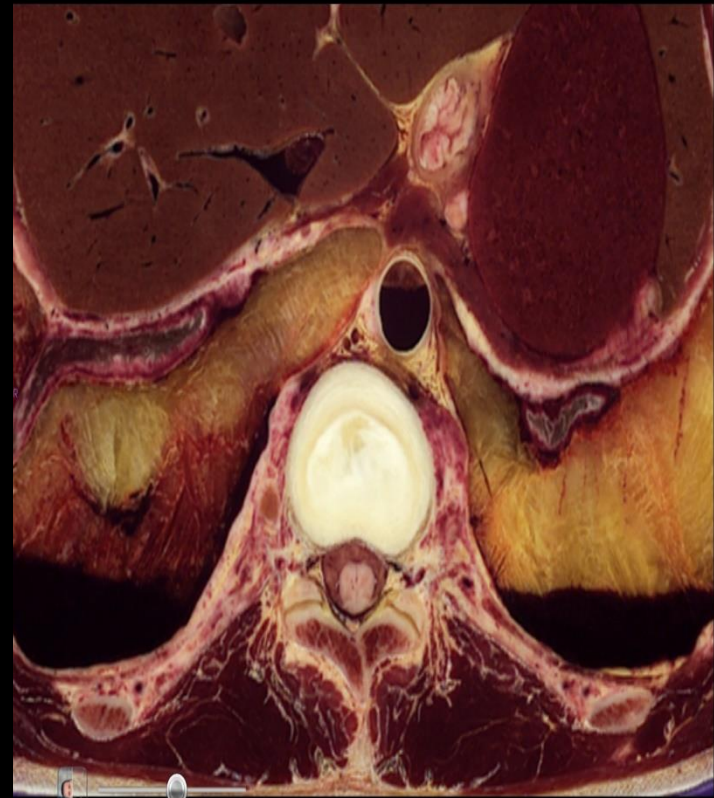

1- MED BR of Dorsal Rami of C5,C6,C7



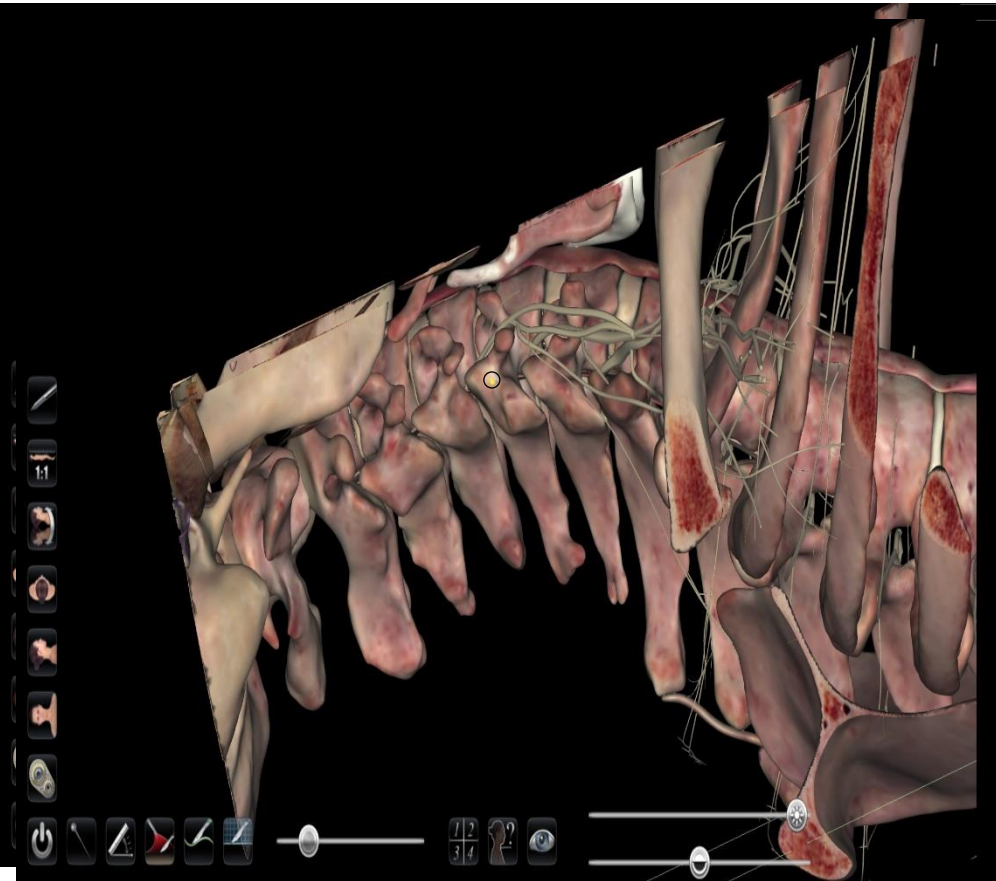

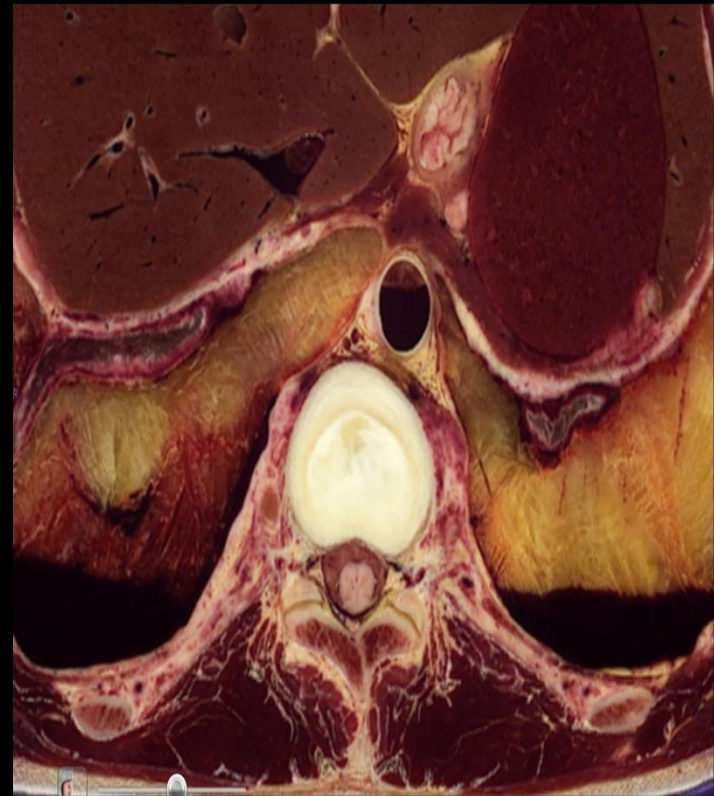

2-MED BR OF C5



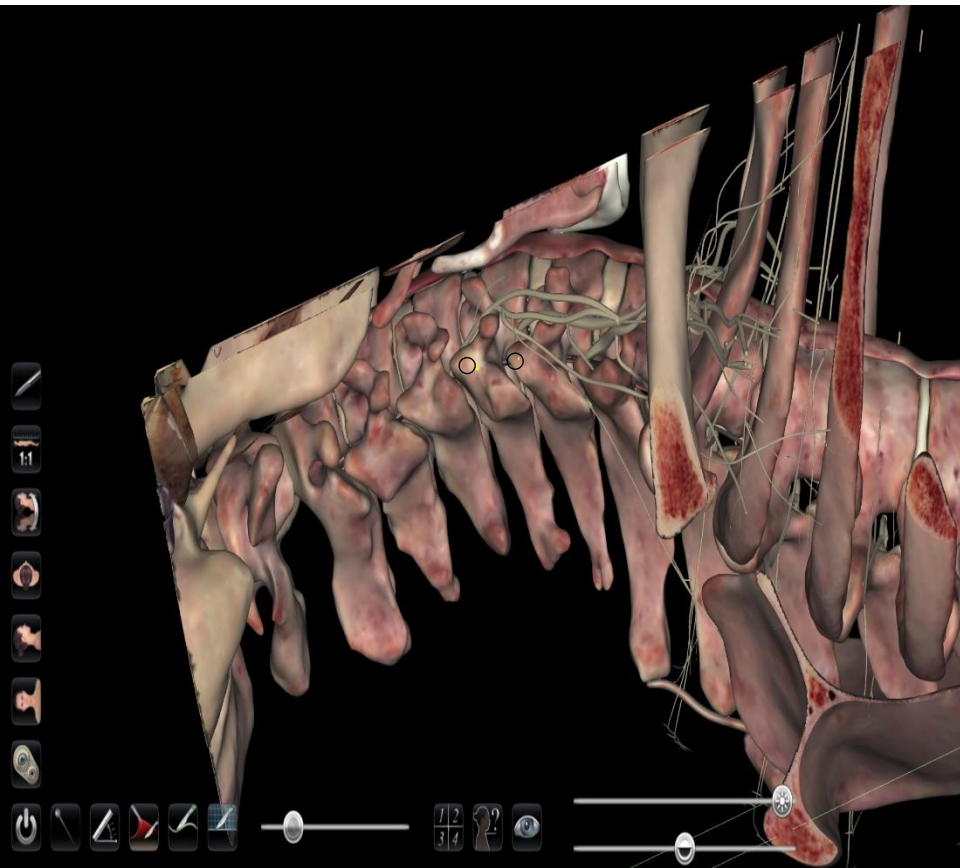

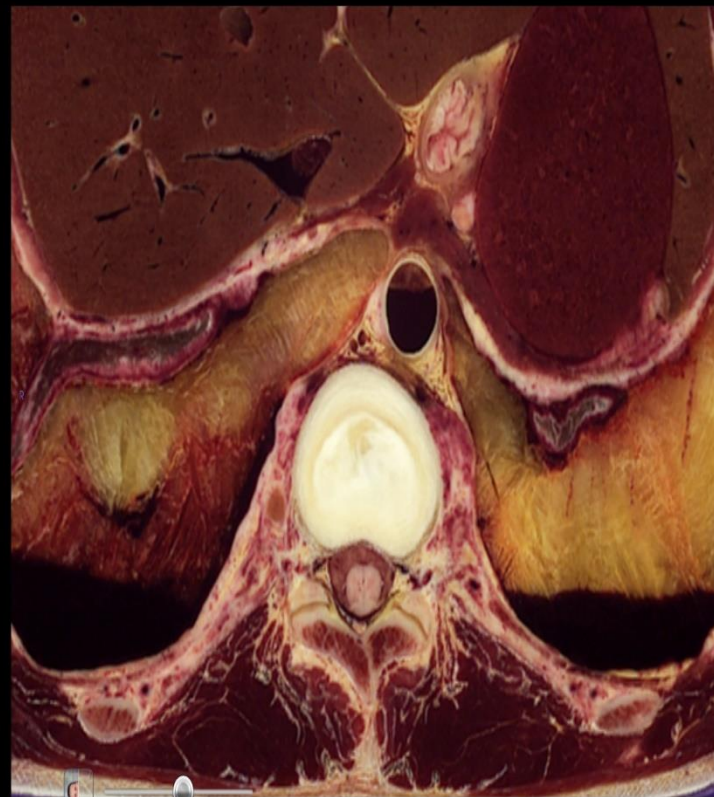

3-MED BR C6



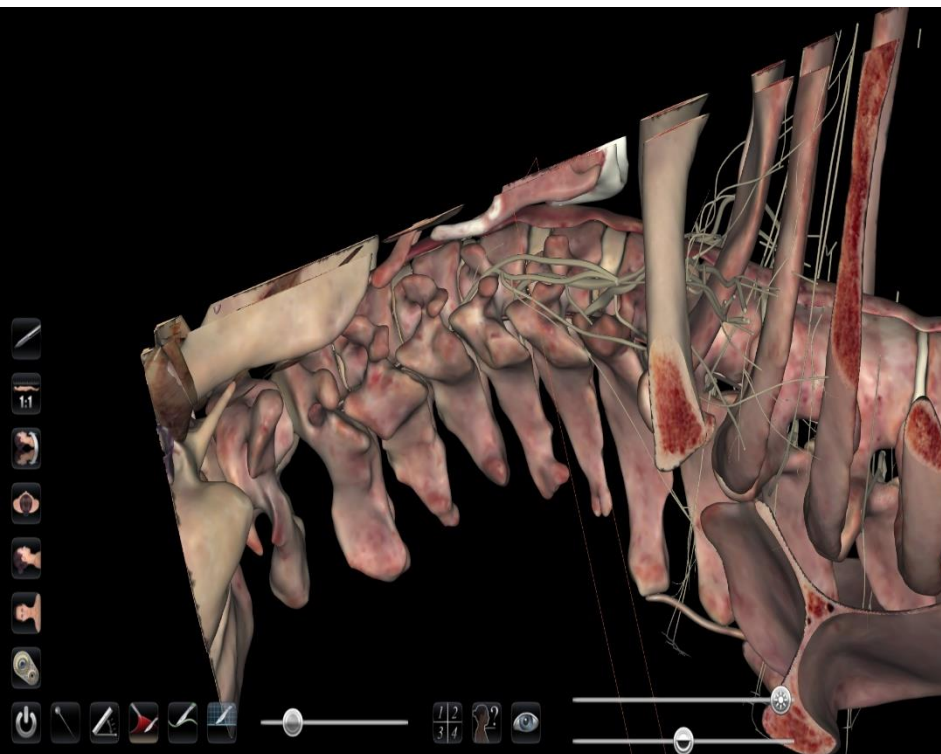

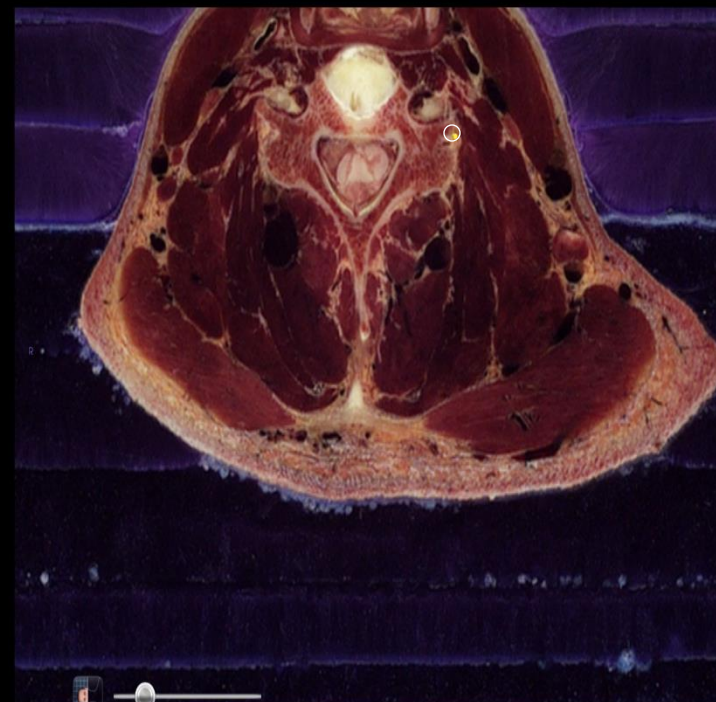

4-MED BR C6 INTERARTICULAR



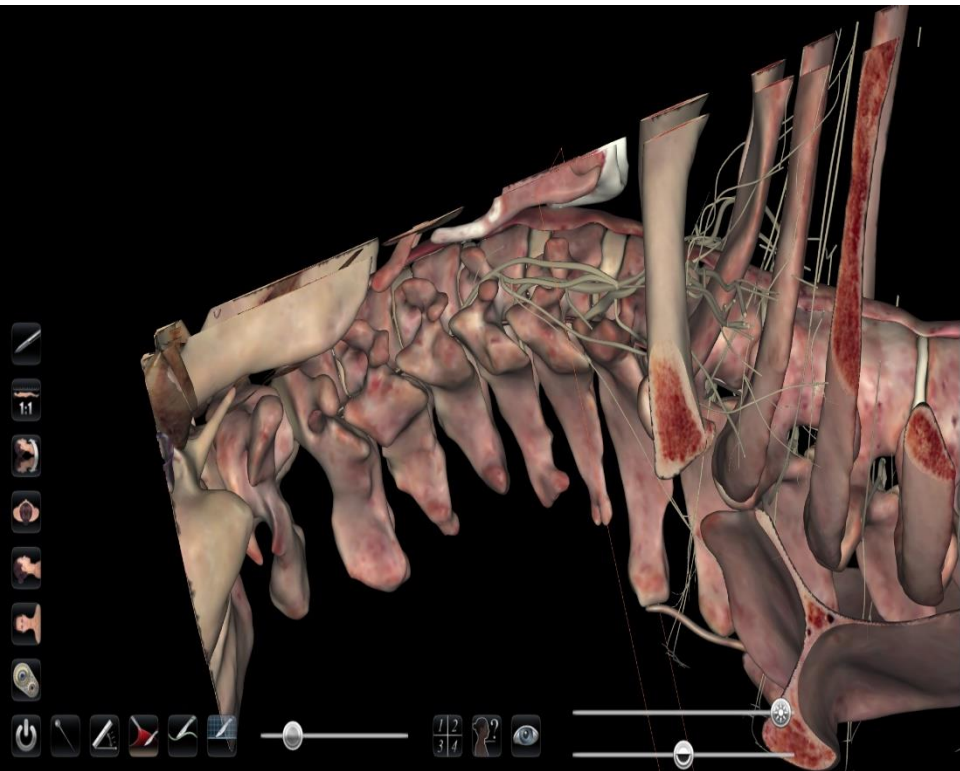

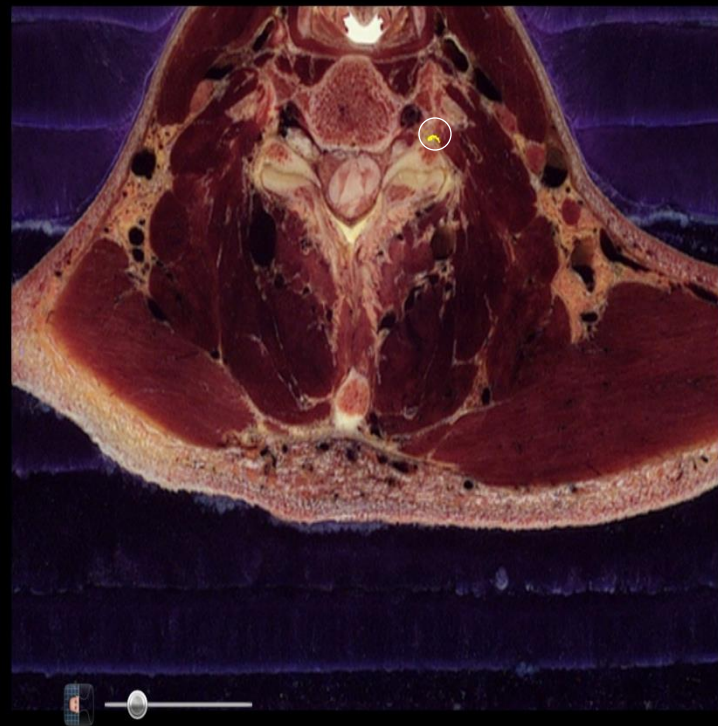

5a-SAP C7 MED BRANCH

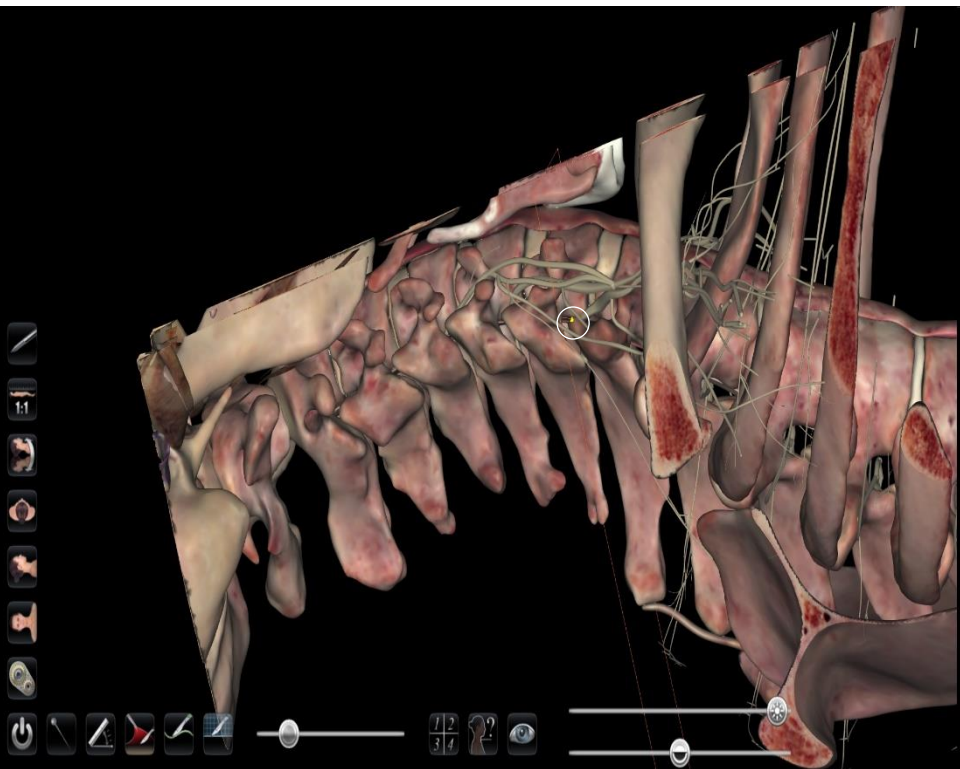

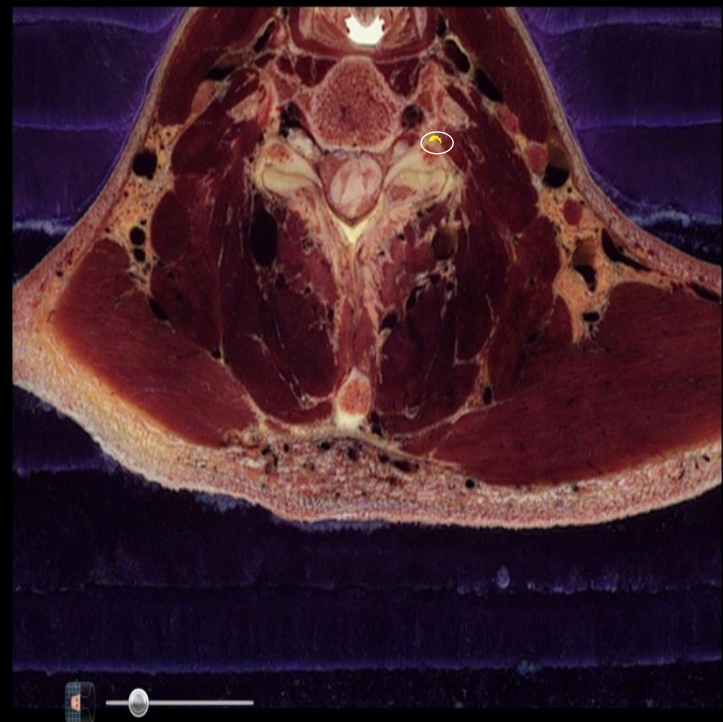

Table: EDU 5.0.1
ANATOMAGE

5b-SAP C7 MED BRANCH



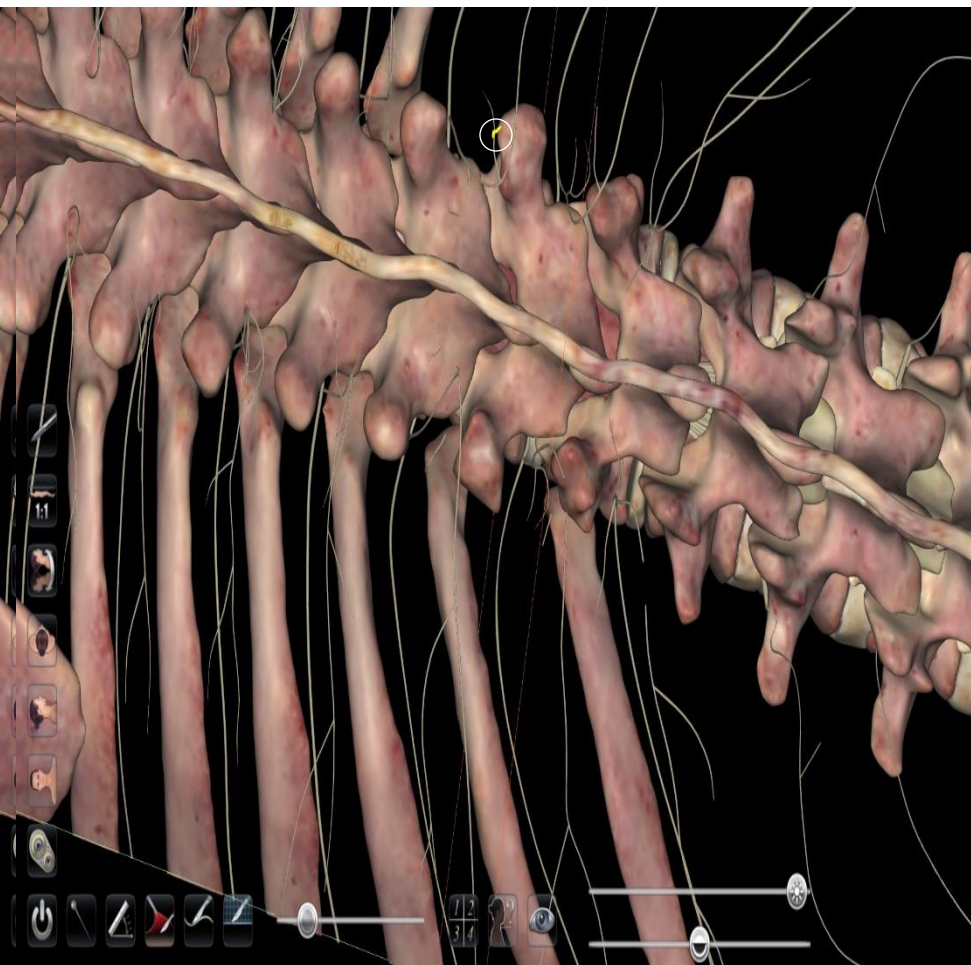

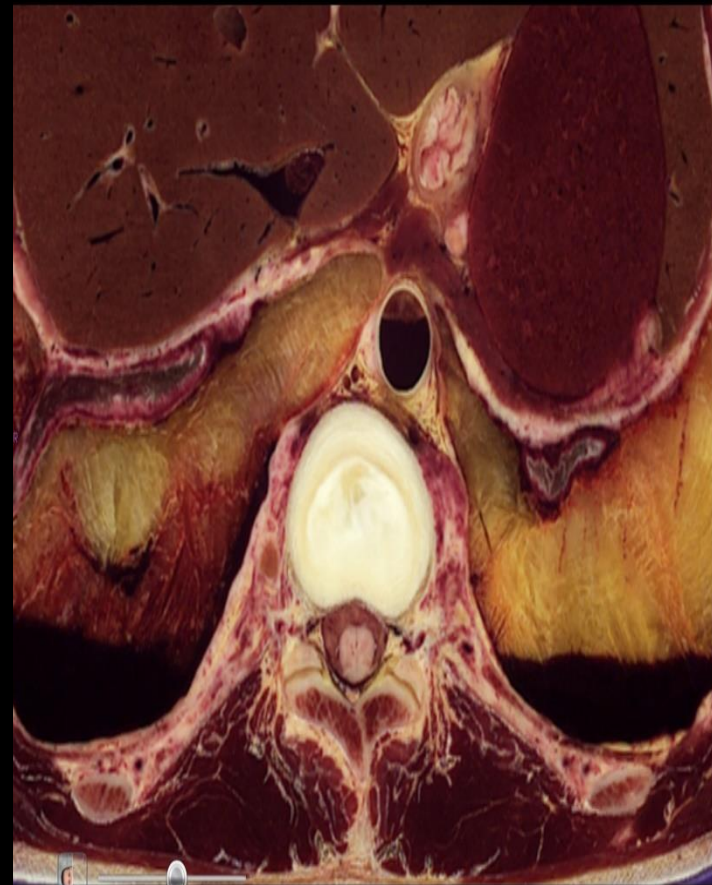

6-MED BR T10 AT TIP TR PR OF T11



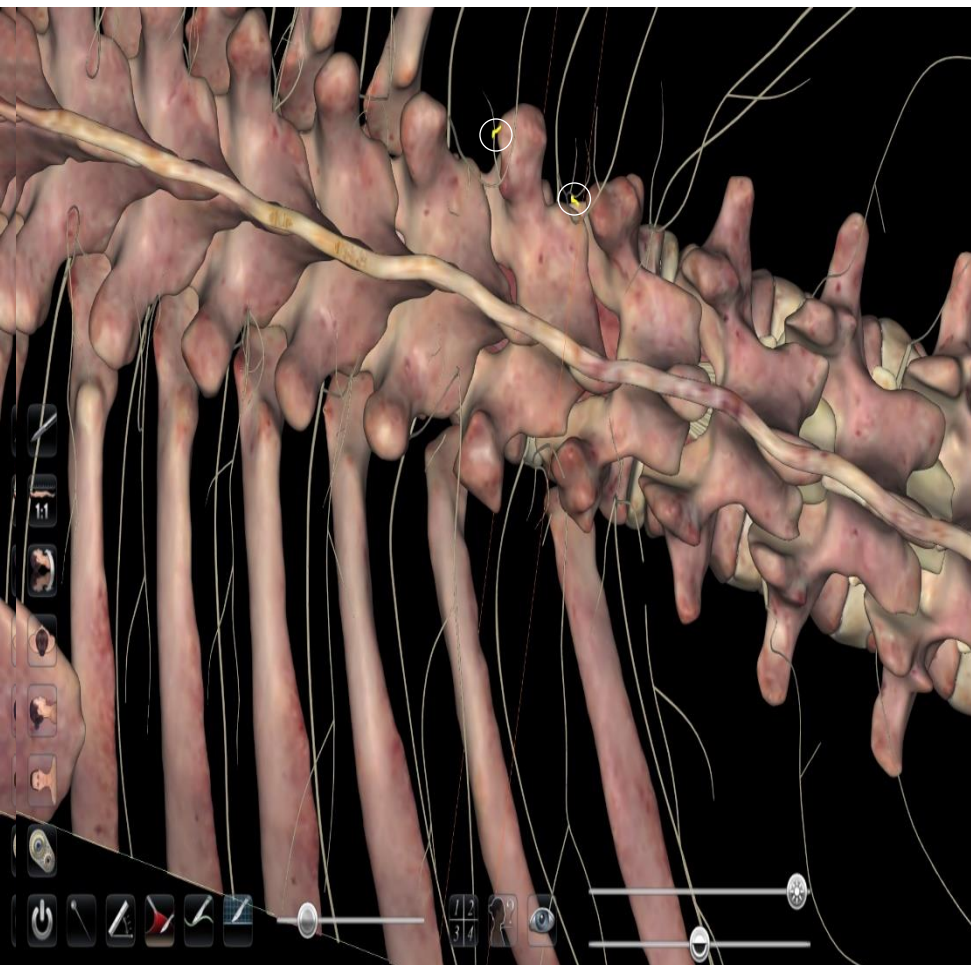

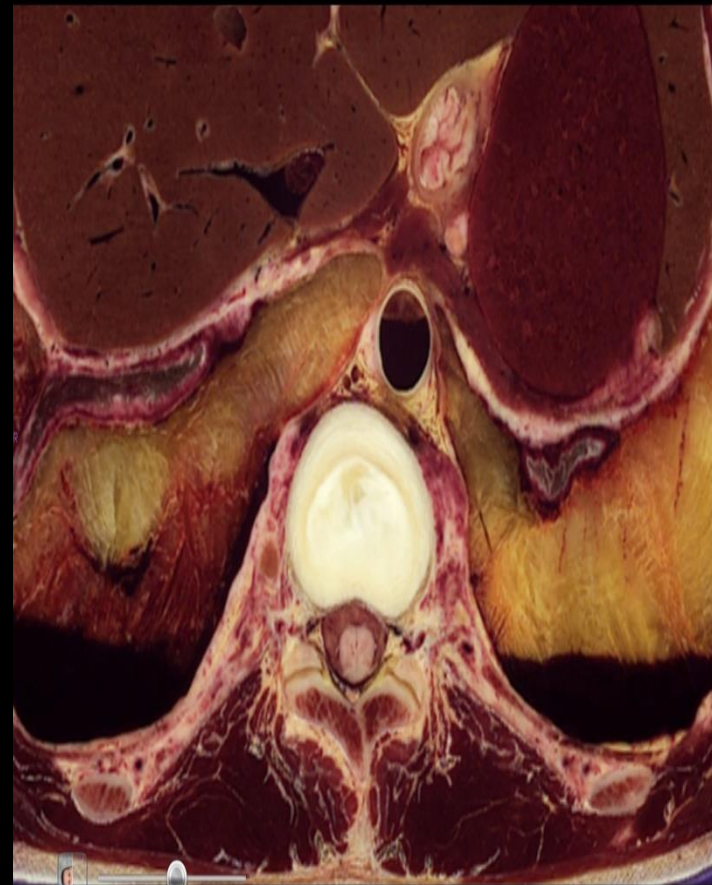

7-T11/T12 FACET DENERVATION



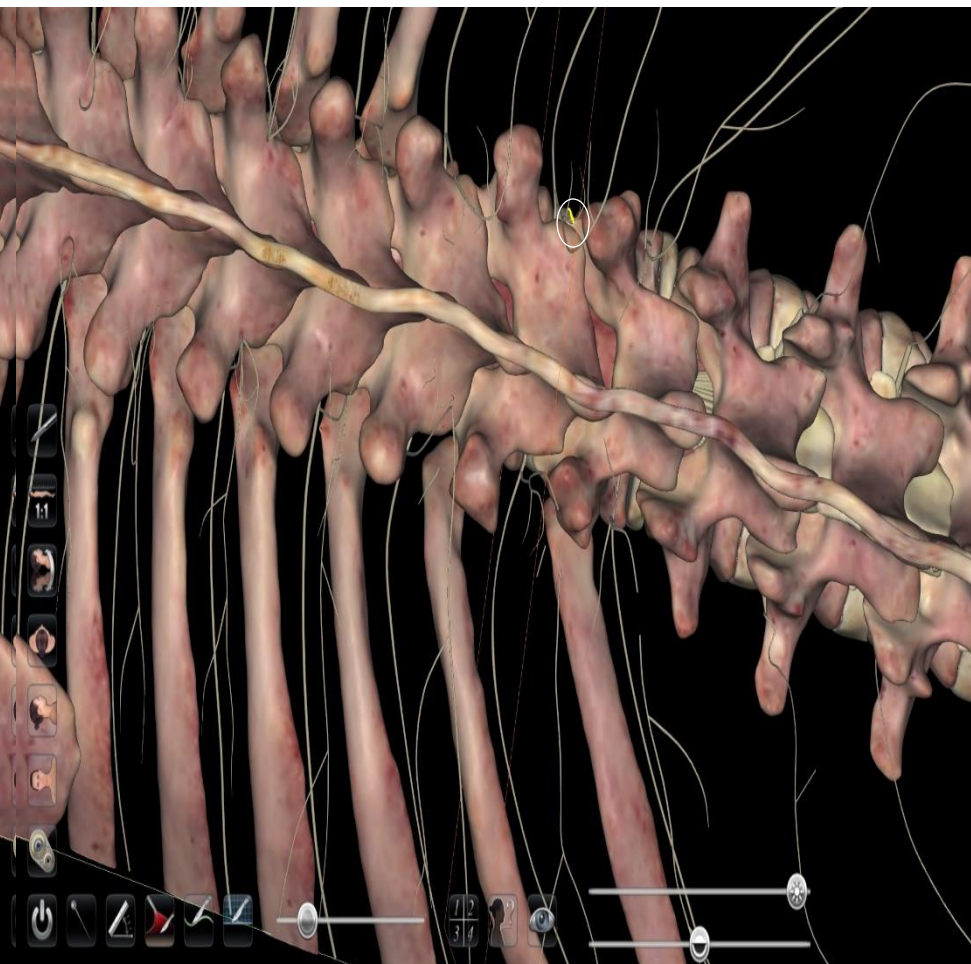

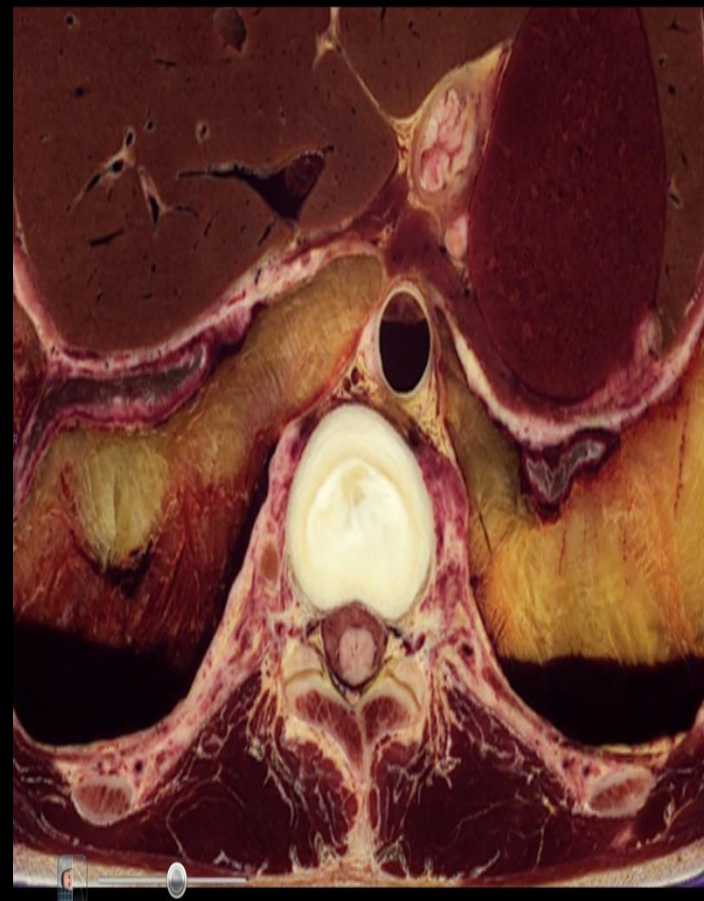

8-RT MED BR T11 at Superior Articular Facet of T12



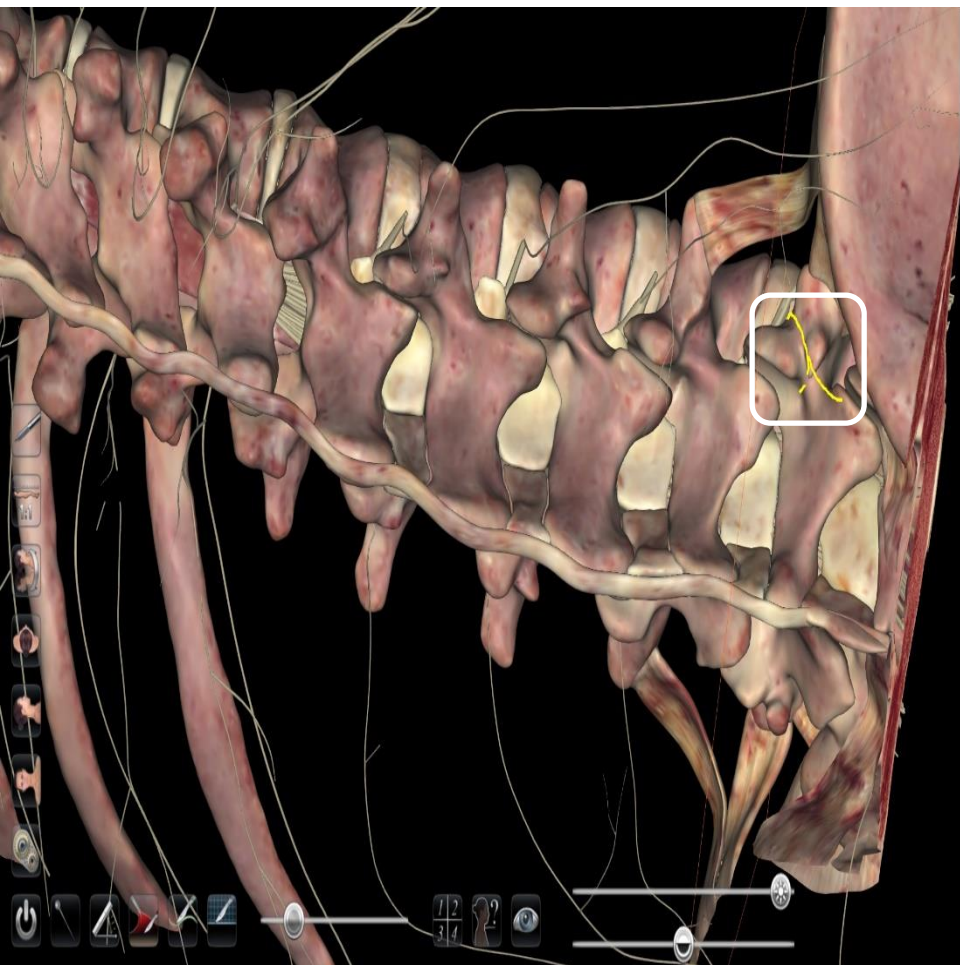

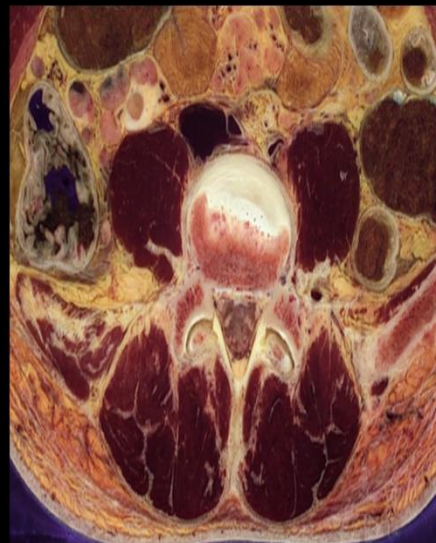

9-MED BR of Dorsal rami of L4



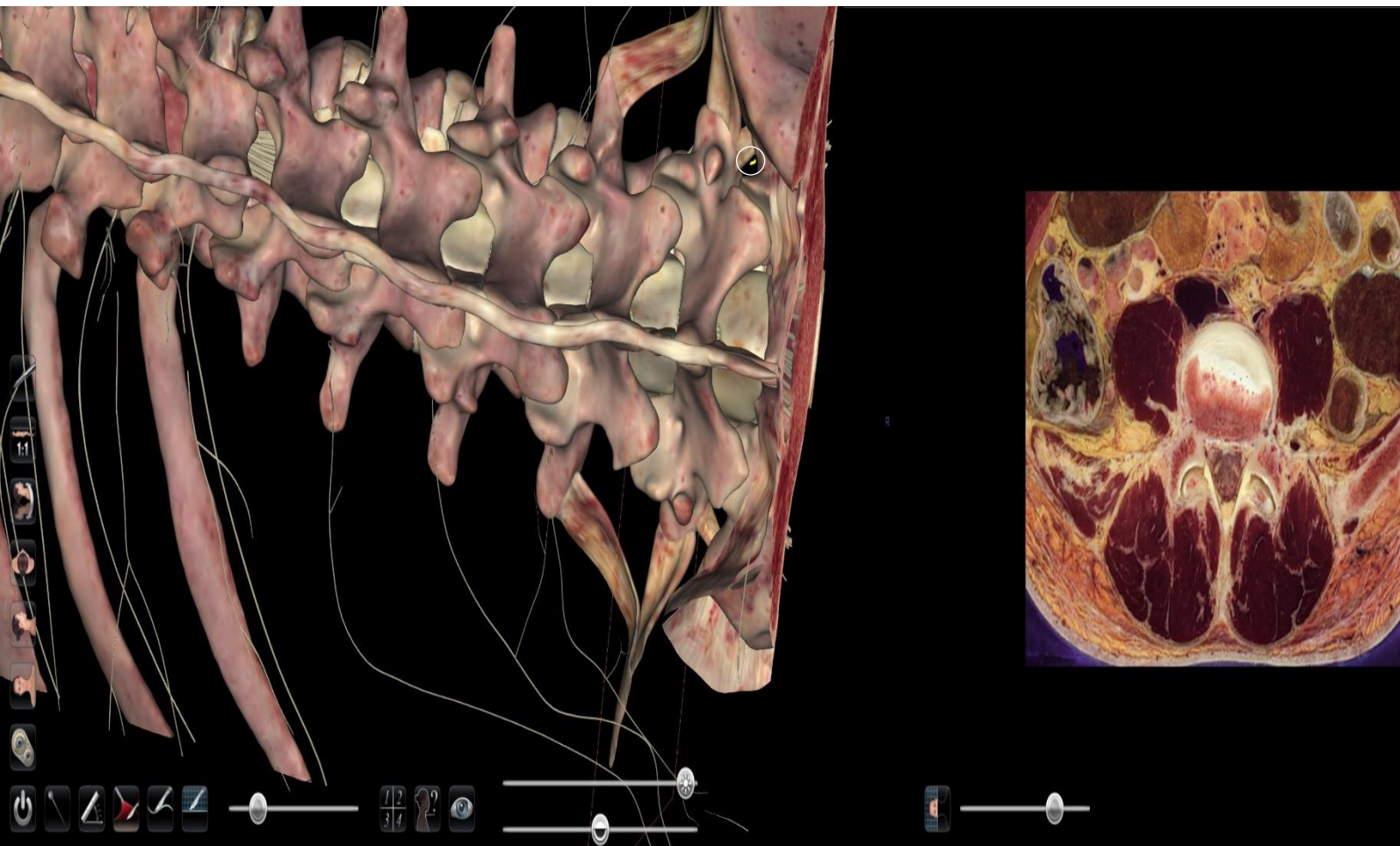

10-MED BR L5



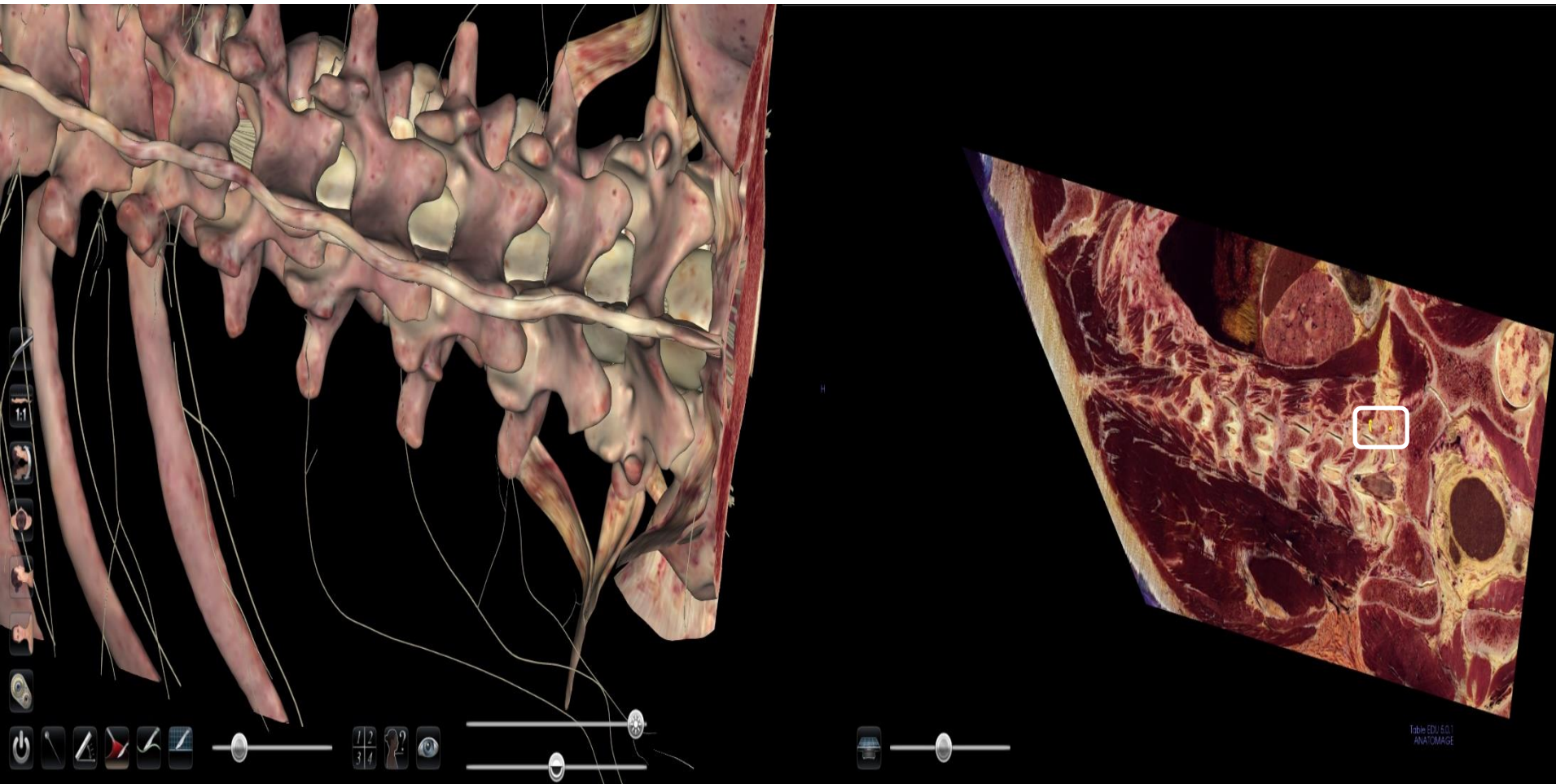

11-RT DORSAL RAMI of L5



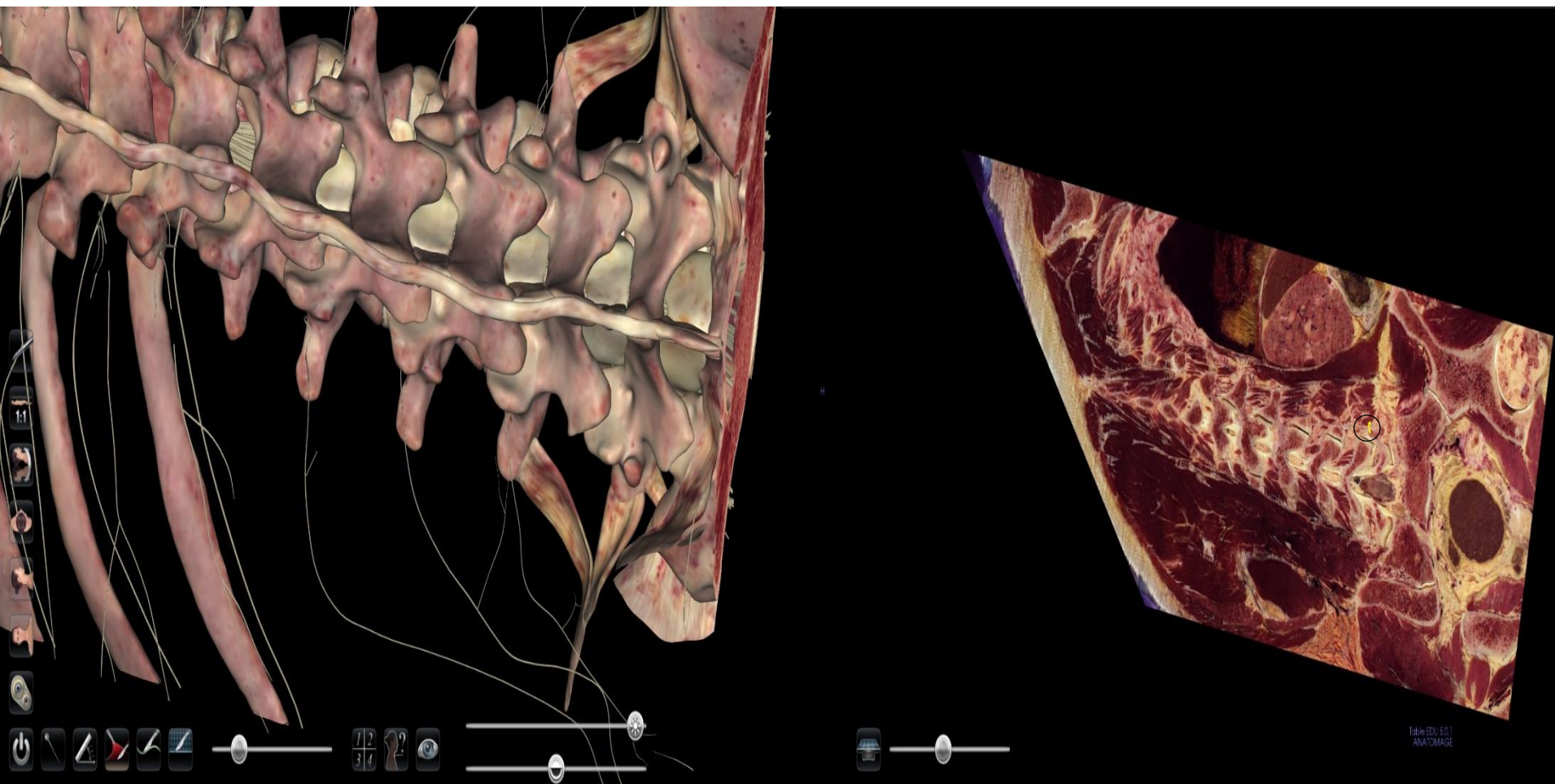

12- MEDIAL DORSAL RAMI L5



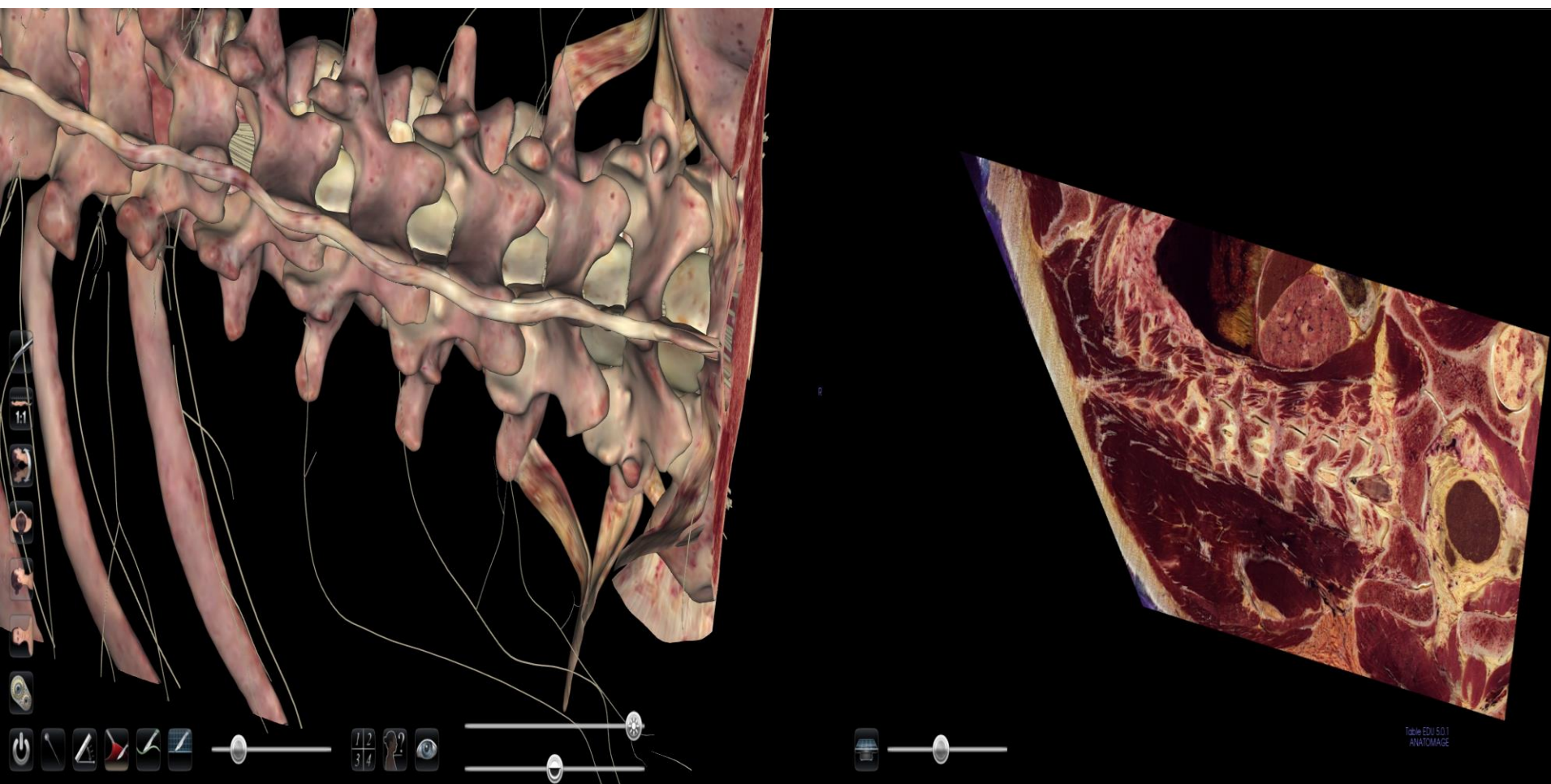

13- L5 SCOTTY