U/S guided Lower Cervical Facet joints interventions

Ahmed Zaghloul

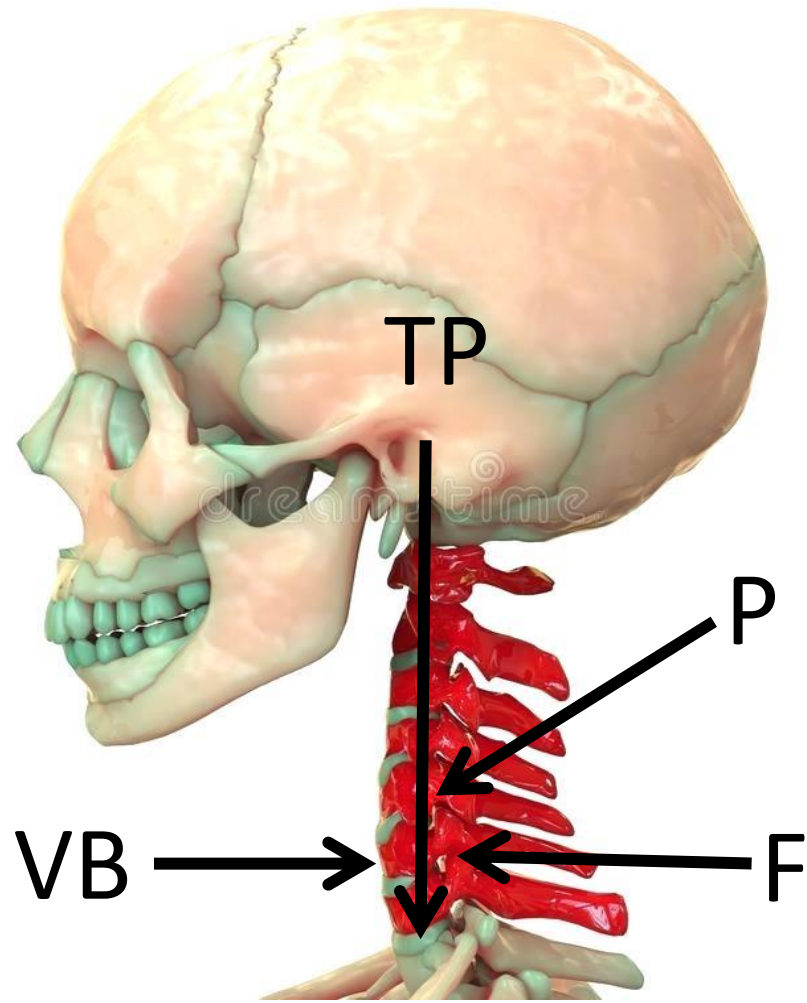

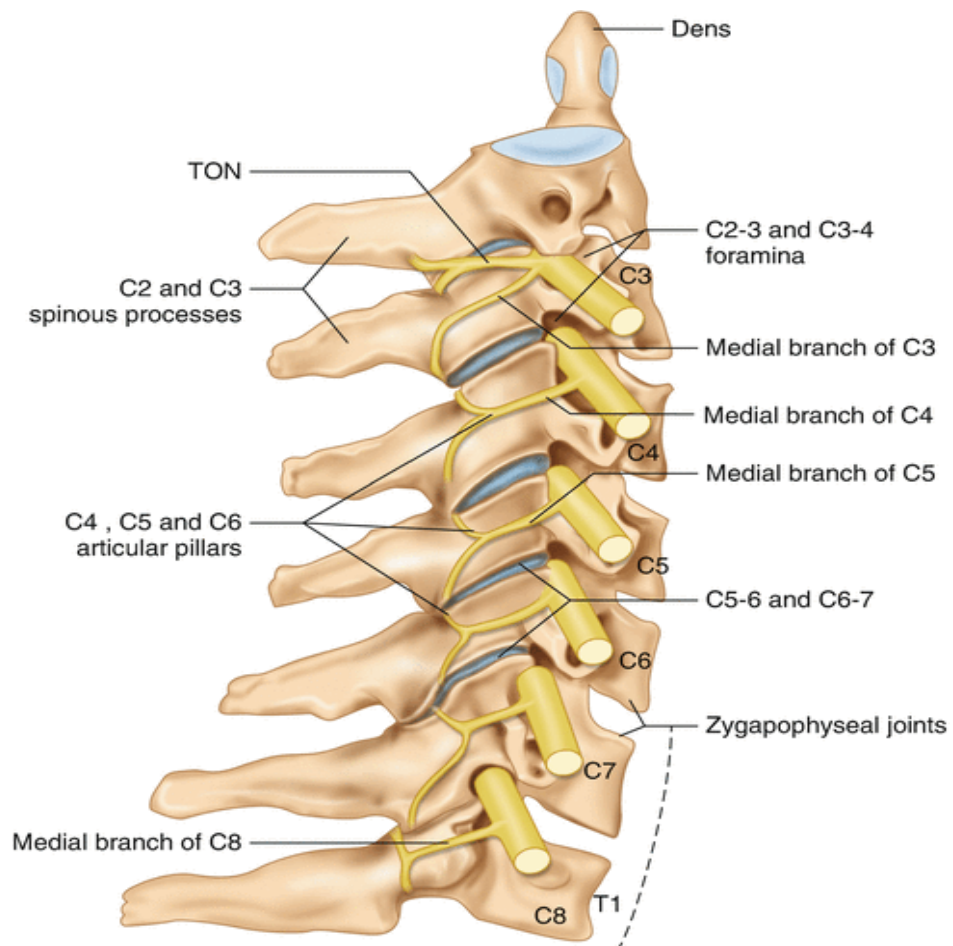

Cervical facets longitudinal



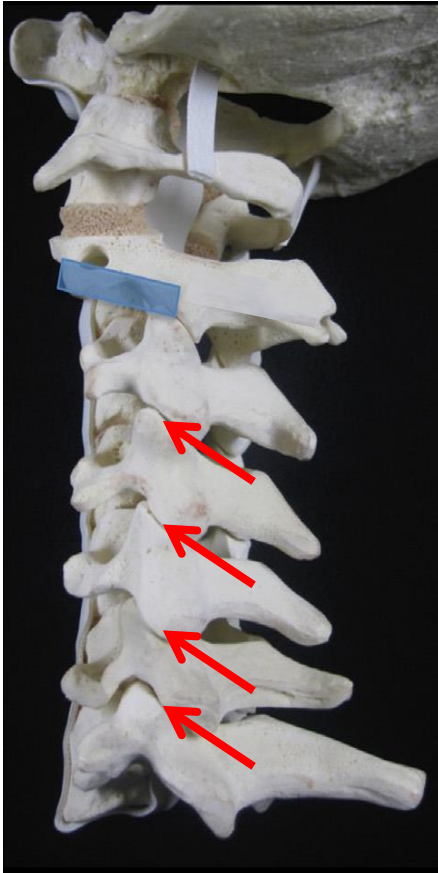

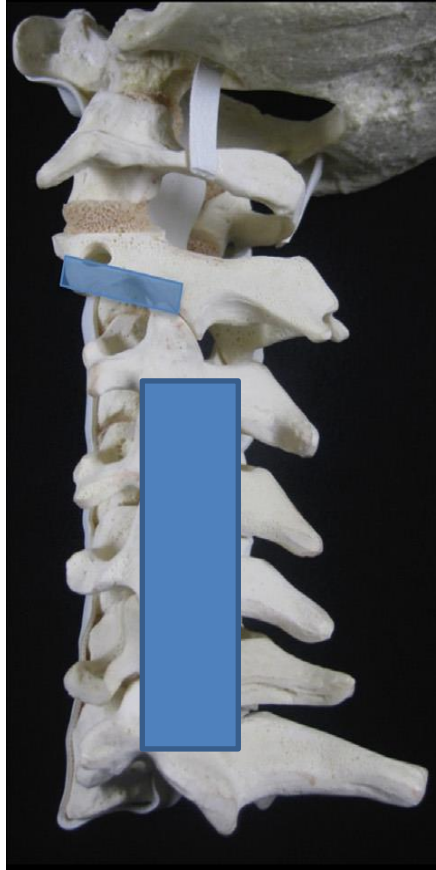

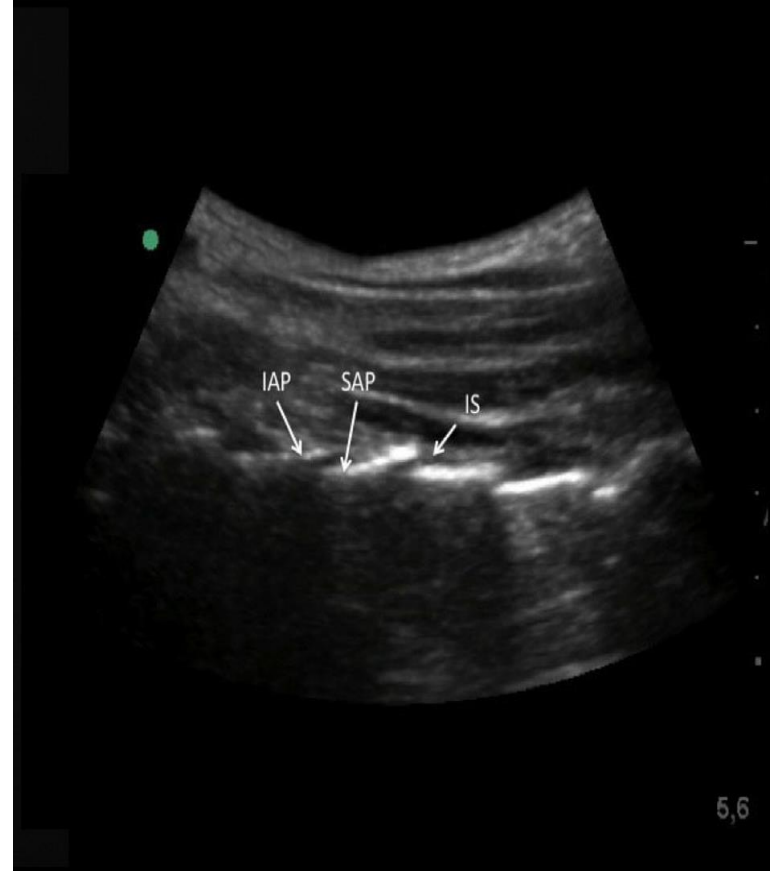

Cervical Facet Transverse



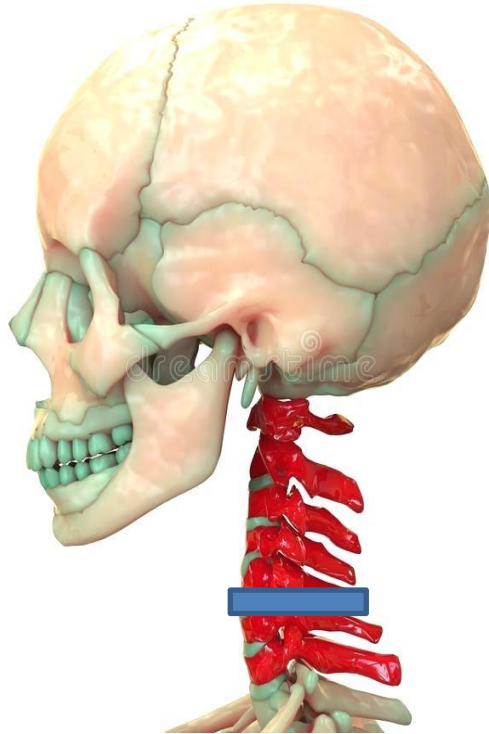

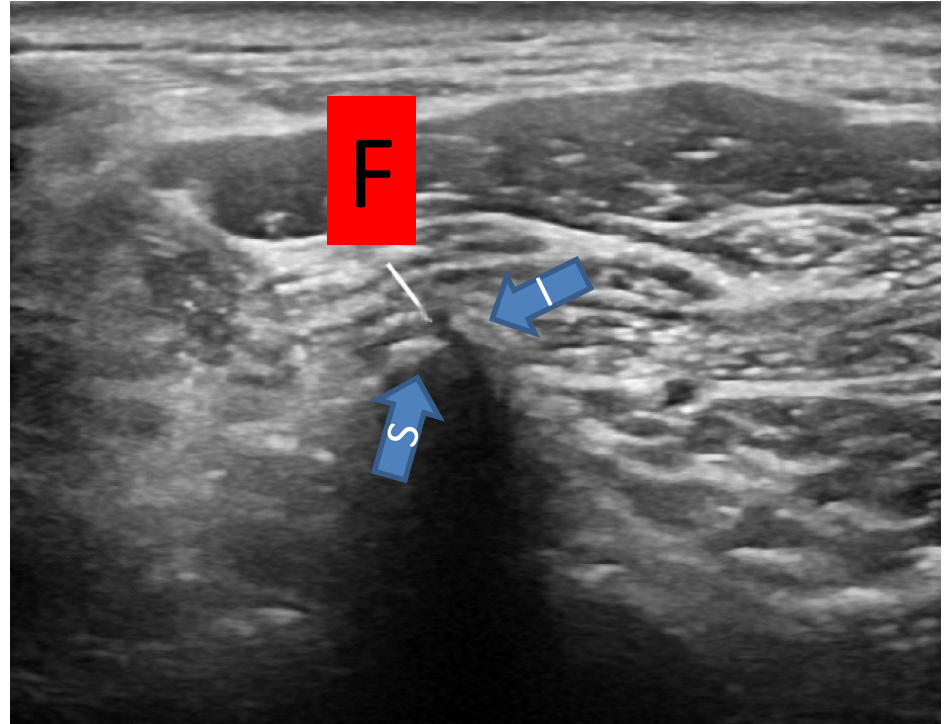

Cervical MB Longitudinal



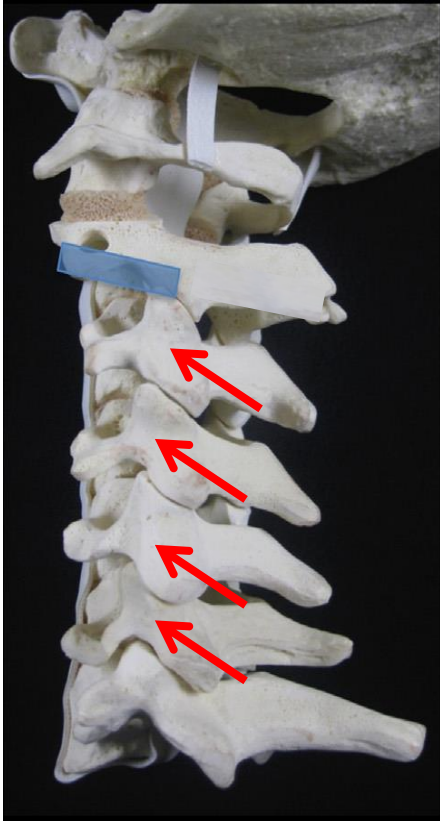

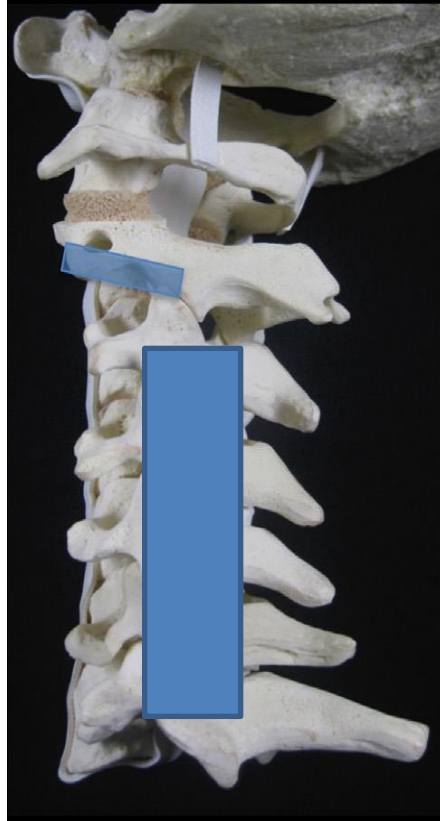

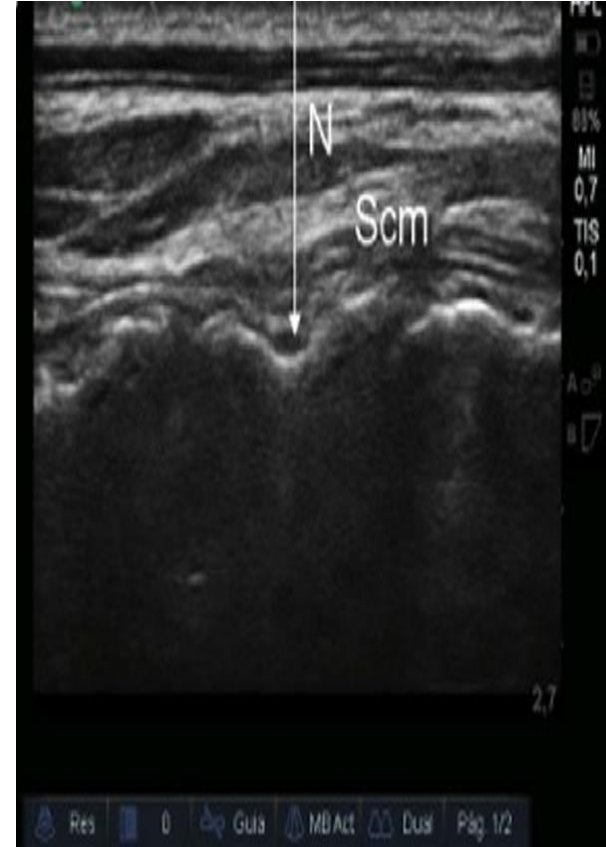

Cervical MB Transverse

